

Internal Opening ●

External Opening*

Concord Hospital MRI Perianal Fistula Worksheet

Patient Name.....

MRN.....DOB.....

Date of Scan.....

Radiologist.....



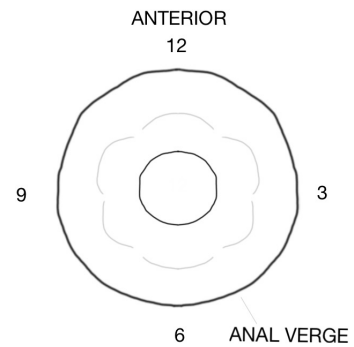

Internal Opening

Position: ____ o'clock

Location in anal canal

Lower 1/3

Middle 1/3

Upper 1/3

External Opening

Position: ____ o'clock

Type of Primary Fistula

(circle one)

Superficial (ie no muscle involvement)

Inter-sphincteric

Trans-sphincteric

Supra-sphincteric

Extra-sphincteric

Accessory tracts/Extensions

No

Yes

Supralevator Sepsis

No

Yes

Associated Abscess

(circle one or more)

Superficial

Inters-sphincteric

Ischio-rectal fossa

Supra-levator

Evidence of previous sphincter injury

No

Yes

